

Filiz Topaloğlu Demir, Burçe Can, Berkant Oman, İlkin Zindancı, Tülay Zenginkinet\*, Mukaddes Kayala

# Segmental Neurofibromatosis: Atypical Localisation

Segmental Nörofibromatosis: Olağan Dışı Yerleşim

## **Abstract**

Neurofibromatosis (NF) is a genetic disease leading pathological findings in skin, soft tissue, bone and nervous system by affecting neural crest cells. Due to its heterogeneity neurofibromatosis was divided into eight different subgroups (NF-I NF-VIII) by Riccardi. Segmental neurofibromatosis (NF type V) is characterized by cutaneous neurofibromas and Café-au-lait spots limited with a segment of dermatome. Here we report this case with numerous, painless cutaneous nodules showing extension from the shoulder to the dorsal aspect of the right hand, since it a rare case.

**Key words:** Neurofibromatosis, segmental neurofibromatosis, NF-V, skin tumors, neural tumors, neurofibroma

Conflicts of Interest: The authors reported no conflict of interest related to this article.

## Özet

Nörofibromatozis (NF), nöral krest hücrelerini etkileyerek, deri, yumuşak doku, kemik ve sinir sisteminde patolojik bulgulara yol açan genetik bir hastalıktır. NF, heterojenitesinden dolayı Riccardi tarafından sekiz alt (NF-I NF-VIII) grupta sınıflandırılmıştır. Segmental nörofibromatozis (NF tip V) spesifik bir segment ya da dermatoma sınırlı, kutanöz nörofibromlar ve/veya Café-au-lait lekeleri ile karakterizedir. Biz, sağ üst ekstremitede proksimalden başlayarak el dorsumuna kadar lineer uzanım gösteren, çok sayıda ağrısız yumuşak nodüllerle prezente olan olgumuzu, nadir bir dermatomal dağılıma sahip olduğu için sunuyoruz.

**Anahtar kelimeler:** Nörofibromatozis, segmental nörofibromatozis, NF-V, deri tümörleri, nöral tümörler, nörofibrom

Çıkar Çatışması: Yazarlar bu makale ile ilgili olarak herhangi bir çıkar çatışması bildirmemiştir.

## Correspondence/ Yazışma Adresi:

İstanbul, Turkey

Medeniyet University Faculty of Medicine,

Göztepe Research and

of Medicine, Göztepe

Research and Training

Training Hospital, Clinic of

Dermatology, İstanbul, Turkey

\*Medeniyet University Faculty

Hospital, Clinic of Pathology,

Filiz Topaloğlu Demir, Medeniyet University Faculty of Medicine, Göztepe Research and Training Hospital, Clinic of Dermatology, İstanbul, Turkey E-mail: filizsvet@yahoo.com Submitted/Geliş Tarihi: 28.12.2013 Accepted/Kabul Tarihi: 04.01.2014

This case report is presented in the 24<sup>th</sup> National Congress of Dermatology realized in Gaziantep from 9 to 13 October 2012

@Copyright 2015 by Turkish Society of Dermatology - Available on-line at www.turkdermatolojidergisi.com

@Telif Hakkı 2015 Türk Dermatoloji Derneği Makale metnine www. turkdermatolojidergisi.com web sayfasından ulaşılabilir.

#### Introduction

Neurofibromatosis (NF) is genetic disorder which affects all neural crest cells (melanocytes, schwann cells and endoneurial fibroblasts) that pathological findings in the skin, soft tissue, bone and nervous system. The heterogenity of the disease directed Riccardi (1) to classify NF into eight subtypes (NF-I to NF-VIII). One of these subtypes (NF-V) is segmental neurofibromatosis (SNF), which presents with cutaneous neurofibromas, and/or caféau-lait macules, that are limited to a spesific segment or dermatoma of the body with no crossing of midline, no family history, and no systemic involvement (1). Here we describe a case of SNF with a very rare dermatomal distribution.

## Case

A 65-year-old man was referred for evaluation of numerous, painless cutaneous nodules located on the dorsal aspect of the right hand, forearm and arm. About 10 years ago he noted the development of a small nodule on the extansor aspect of his right arm and all the other nodular lesions appearred 2 years ago after a pain on his arm. The lesions do not itch, burn, or bleed. No other members of his family or close relatives exhibited a similar condition. Past

medical history was unremarkable except for a basal cell carcinoma.

Physical examination revealed multiple, soft, dome-shaped, skin colored or reddish nodules ranging in size from 3 mm to 1.8 cm in diameter, arranged linearly in a dermatomal distribution from the right shoulder to the dorsal aspect of the right hand (Figure 1). The nodules were manually invaginated into the skin with pressure (button-hole sign). Examination of the rest of the skin was normal. A biopsy specimen of the nodule showed typical features of neurofibroma (Figure 2). Cafe-au-lait macules, axillary freckling and lisch nodules on the iris were absent. Complete blood cell count, chemical studies, chest X-ray and nuclear magnetic resonance imaging of the head were normal. These features were consistent with our clinical diagnosis of SNF.

### Discussion

NF has an autosomal dominant inheritance and is a member of the neurocutaneous syndromes (phakomatoses). SNF was first described by Crowe et al. in 1956 (2). Ricardi incorporated SNF in his classification as type V. He thought that a postzygotic somatic mutation, in primitive neural crest cells, is the most likely cause for development and thus the lesion should be strictly non-inherited (1). Roth et al. also categorized this disease as true segmental, localized with deep involvement, hereditary, and bilateral type (3). The classification was manipulated by Weiss et al. a) "Classic" NF1 b) Whole gene deletion phenotype NF 1, and c) Alternate forms of NF1 (i.e. with incomplete/atypical features). SNF was included in the third category as a localized form of neurofibromatosis (4).

Incidence peaks in people aged 10-30 years and a second peak occurs between 50-70 years (5). Most commonly, patients present with only neurofibromas. The neurofibromas are mostly asymptomatic and range in size from 0.1 cm to several centimeters in diameter. They tend to arise in dermatomal distribution, most commonly cervical, followed by thoracic, lumbar, and sacral region. Pigmentary findings are common in children whereas, in adults neurofibromas are more common (6). In the majority of the cases that are characterized by pigmentary abnormalities, lesions tend to follow the lines of Blaschko (7).

In our case, neurofibromas were arranged linearly in a dermatomal distribution from the right shoulder to the dorsal aspect of the right hand. In literature only a few cases reported locating on the upper extremity (Table 1). As in our patient, both upper extremity and hand involvement, only one case has been reported (8). No other stigmata of NF was found, and no cases of NF were known in the patient's family.

Patients who present with only neurofibromas, need to be examinated carefully for the criteria of generalized form of NF-1 and should be followed to detect any systemic complications that may occur.

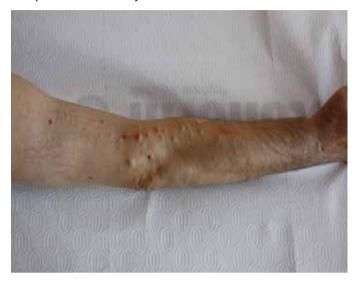

Figure 1. Dome-shaped, skin colored or reddish nodules arranged linearly in a dermatomal distribution from the right shoulder to the dorsal aspect of the right hand

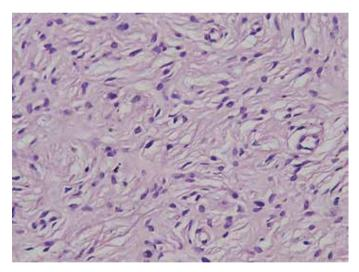

Figure 2. 40x H&E Spindle-oval nucleated, S100 (+) and Vimentin (+) cell proliferation without necrosis, mitosis and atypia

Table 1. Characteristics of patients with segmental neurofibromatosis of the upper extremity*							
Case No	Sex	Age of Onset	Site	CI	SI	FH	Reference No
1	F	40	Bi: A, H	NF	-	-	7
2	F	NS	R: H, FA	CALM, NF	-	-	8
3	M	13	L: FA, H	CALM, NF	HL	-	9
4	M	55	R: A, FA, H	NF	-	-	CR

A: arm, Bi: bilateral, CI: cutaneous involvement, CR: current report, F: female, FA: forearm, FH: family history, H: hand, HL: Hodgkin lymphoma, L: left, M: male, NS: not stated, R: right, SI: systemic involvement, present, -, absent

\*We only include patients who was diagnosed as having segmental neurofibromatosis of the arm and/or forearm and hand.

#### References

- Riccardi VM. Neurofibromatosis: Clinical heterogeneity. Curr Probl Cancer 1982;7:1-34.
- Crowe FW, Schull WJ, Neel JV. A clinical, pathological and genetic study of multiple neurofibromatosis. Charles CThomas, Publisher, Springfield, IL; 1956.
- 3. Roth RR, Martines R, James WD. Segmental neurofibromatosis. Arch Dermatol 1987;123:917-20.
- 4. Weiss SW, Goldblum JR. Enzinger and Weiss Soft Tissue Tumors. 4th edn. London: Mosby, St Louis; 2001. Benign tumors of peripheral nerves and malignant tumors of peripheral nerves; pp. 1111-322.
- 5. Finley EM, Kolbusz RV. Segmental neurofibrotnatosis clinically appearing as a nevus spilus. Int J Dermatol 1993;32:358-60.
- 6. Hager CM, Cohen PR, Tschen JA. Segmental neurofibromatosis: Case reports and review. J Am Acad Dermatol 1997;37:864-90.
- 7. Victor FC. Segmental neurofibromatosis. Dermatol Online J 2005;11:20-
- Ilyas AM, Nourissat G, Jupiter JB. Segmental neurofibromatosis of the hand and upper extremity: a case report. J Hand Surg Am 2007;32:1538-42.